Kategorie:Poznávčka - Histologie - Slinné žlázy

Media in category "Poznávčka - Histologie - Slinné žlázy"

The following 11 files are in this category, out of 11 total.



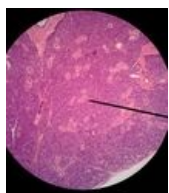

14 Parotis.jpg
1,920 × 2,201;
1.49 MB



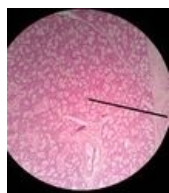

15 Submandibula...
1,910 × 2,191;
1.41 MB



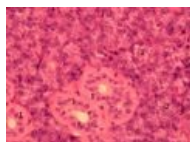

Gl parotis 4.jpg
1,037 × 778; 241
KB



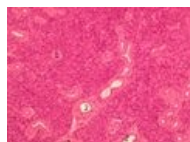

Gl parotis9.jpg
1,037 × 778; 349
KB



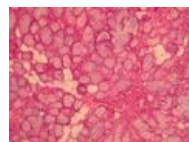

Gl sublingualis Z...
1,296 × 972; 233
KB



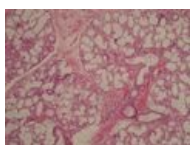

Gl submandibula...
1,037 × 778; 276
KB



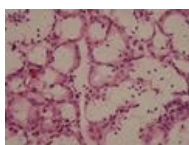

Glandula subling...
1,296 × 972; 174
KB



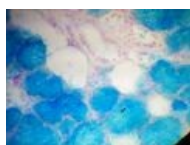

Glandula subling...
640 × 480; 115 KB



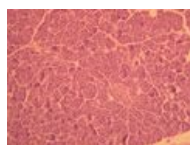

Pankreas 2.jpg
1,037 × 778; 269
KB



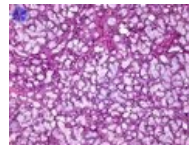

Podjazyková žláz...
600 × 480; 117 KB



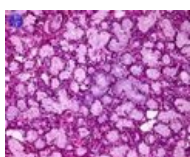

Podjazyková žláz...
600 × 480; 95 KB