Kategorie:Yale Rosen

Media in category "Yale Rosen"

The following 137 files are in this category, out of 137 total.



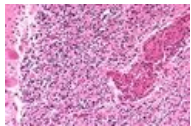

Angiitis cns A72-...
533 × 352; 110 KB



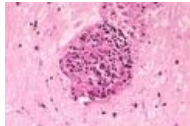

Angiitis cns A72-...
533 × 361; 56 KB



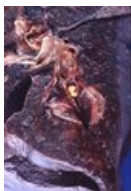

Aspirated korn ker...
444 × 640; 209 KB



Aspiration 1.jpg
331 × 500; 139 KB



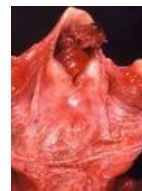

Aspiration 2.jpg
465 × 640; 167 KB



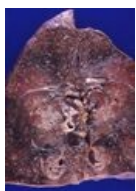

Aspiration pneu...
451 × 640; 316 KB



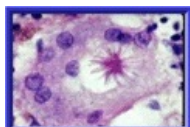

Asteroidní tělísko...
211 × 142; 12 KB



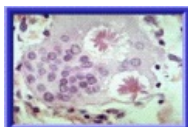

Asteroidní tělísko...
215 × 146; 12 KB



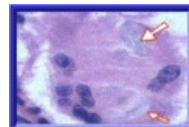

Calcium-oxalátov...
213 × 147; 11 KB



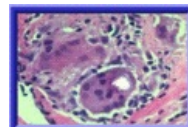

Calcium-oxalátov...
214 × 150; 14 KB



Cholesterolový kr...
214 × 144; 16 KB



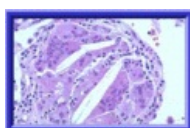

Cholesterolový kr...
212 × 140; 11 KB



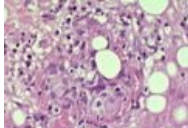

Fibrin ring granul...
533 × 403; 83 KB



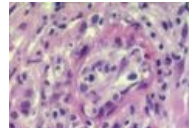

Fibrin ring granul...
533 × 400; 64 KB



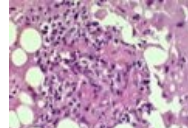

Fibrin ring granul...
533 × 407; 77 KB



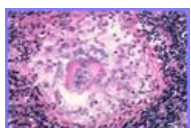

Granuloma non-n...
310 × 210; 28 KB



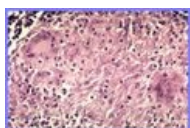

Granuloma non-n...
310 × 210; 31 KB



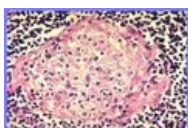

Granuloma non-n...
310 × 210; 35 KB



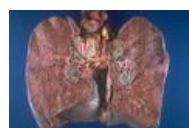

Gross sarcoid bhl...
500 × 333; 46 KB



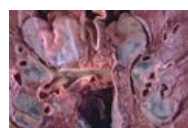

Gross sarcoid bhl...
600 × 397; 74 KB



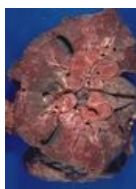

Gross sarcoid bhl...
424 × 600; 67 KB



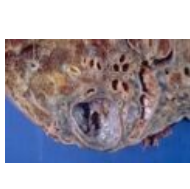

Gross sarcoid ho...
500 × 333; 48 KB



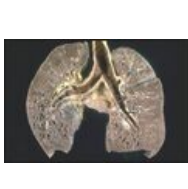

Gross sarcoid ho...
768 × 512; 98 KB



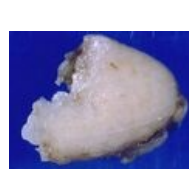

Gross sarcoid LN...
600 × 446; 47 KB



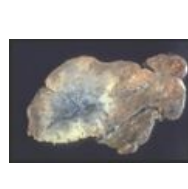

Gross sarcoid no...
500 × 333; 29 KB



Gross sarcoid sca...
500 × 333; 60 KB



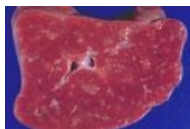

Gross sarcoid spl...
600 × 428; 55 KB



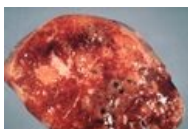

Gross sarcoid spl...
600 × 420; 62 KB



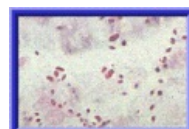

Hamazakiho-Wes...
216 × 149; 11 KB



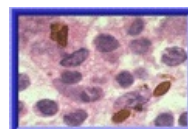

Hamazakiho-Wes...
215 × 149; 12 KB



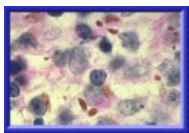

Hamazakiho-Wes...
212 × 144; 12 KB



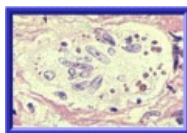

Hamazakiho-Wes...
213 × 147; 12 KB



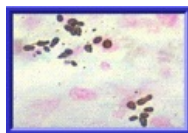

Hamazakiho-Wes...
212 × 146; 10 KB



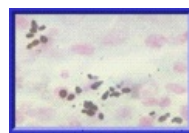

Hamazakiho-Wes...
210 × 142; 7 KB



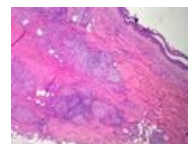

Kveim test 1.jpg
533 × 400; 104 KB



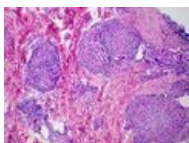

Kveim test 2.JPG
533 × 400; 111 KB



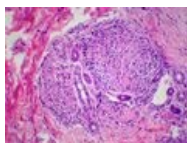

Kveim test 3.JPG
533 × 400; 82 KB



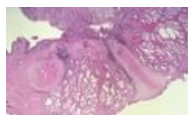

Necrobiotic post-...
533 × 310; 62 KB



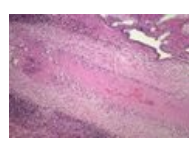

Necrobiotic post-...
533 × 355; 87 KB



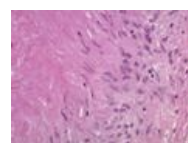

Necrobiotic post-...
533 × 387; 45 KB



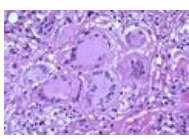

Obrovské mnoho...
533 × 360; 72 KB



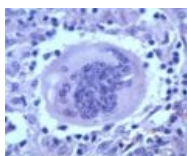

Obrovské mnoho...
533 × 429; 54 KB



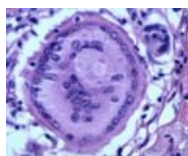

Obrovské mnoho...
533 × 427; 57 KB



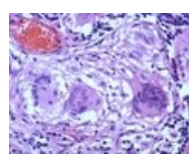

Obrovské mnoho...
533 × 404; 71 KB



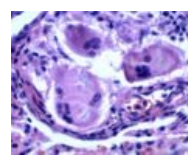

Obrovské mnoho...
533 × 411; 56 KB



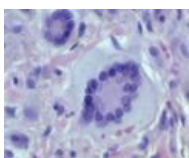

Obrovské mnoho...
533 × 438; 46 KB



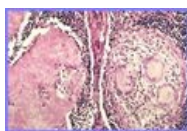

Osud granulomu ...
310 × 210; 32 KB



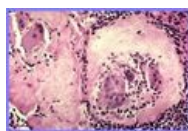

Osud granulomu ...
310 × 210; 28 KB



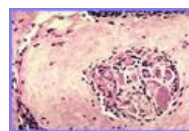

Osud granulomu ...
310 × 210; 27 KB



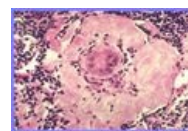

Osud granulomu ...
310 × 210; 28 KB



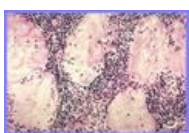

Osud granulomu ...
310 × 210; 28 KB



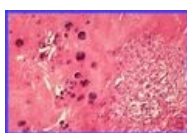

Osud granulomu ...
310 × 210; 25 KB



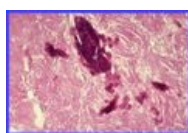

Osud granulomu ...
310 × 210; 25 KB



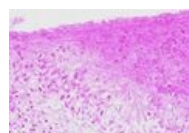

Rheumatoid nod ...
533 × 367; 53 KB



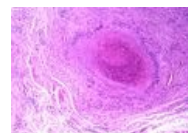

Rheumatoid nod ...
533 × 371; 93 KB



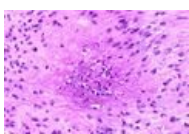

Rheumatoid nod ...
533 × 357; 60 KB



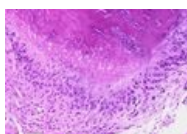

Rheumatoid nod ...
533 × 370; 69 KB



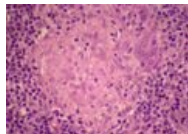

Sarcoid -LN2 SP0...
533 × 392; 60 KB



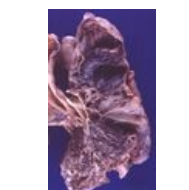

Sarcoid gross lun...
400 × 683; 62 KB



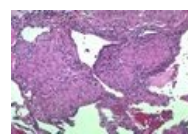

Sarcoid lunginv1...
600 × 401; 84 KB



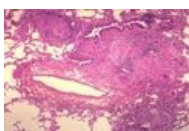

Sarcoid lunginv1...
600 × 396; 97 KB



Sarcoid lunginv2...
600 × 394; 116 KB



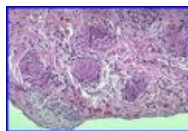

Sarcoid lunginv6...
262 × 178; 24 KB



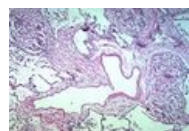

Sarcoid lunginv7...
600 × 399; 126 KB



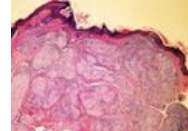

Sarcoid skin S75-...
608 × 456; 182 KB



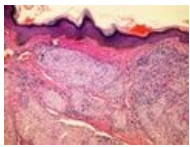

Sarcoid skin S75-...
608 × 456; 179 KB



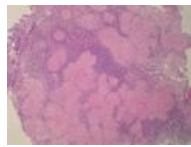

Sarcoid-LN SP03-...
533 × 400; 68 KB



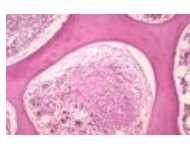

Sarcoidosis extra...
600 × 392; 80 KB



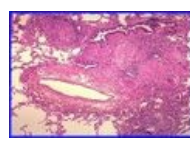

Sarkoidóza - hist...
262 × 178; 24 KB



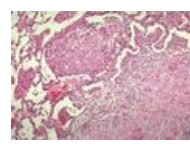

Sarkoidóza - hist...
600 × 414; 125 KB



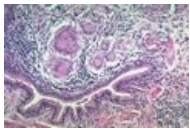

Sarkoidóza - hist...
600 × 398; 106 KB



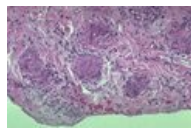

Sarkoidóza - hist...
600 × 393; 87 KB



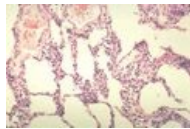

Sarkoidóza - výv...
600 × 401; 72 KB



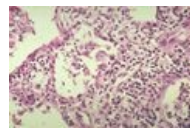

Sarkoidóza - výv...
600 × 396; 75 KB



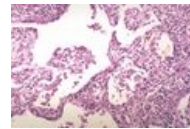

Sarkoidóza - výv...
600 × 399; 91 KB



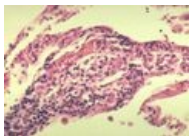

Sarkoidóza - výv...
600 × 432; 67 KB



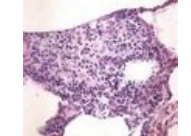

Sarkoidóza - výv...
490 × 587; 97 KB



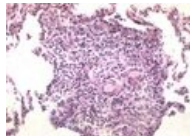

Sarkoidóza - výv...
600 × 441; 88 KB



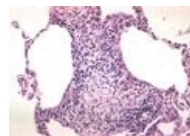

Sarkoidóza - výv...
600 × 419; 83 KB



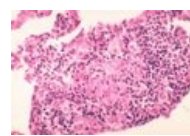

Sarkoidóza - výv...
600 × 406; 62 KB



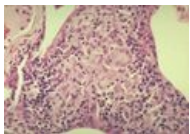

Sarkoidóza - výv...
600 × 420; 75 KB



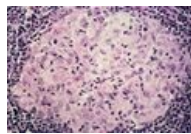

Sarkoidóza - výv...
600 × 409; 87 KB



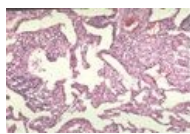

Sarkoidóza - výv...
600 × 406; 125 KB



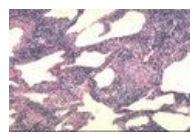

Sarkoidóza - výv...
585 × 383; 107 KB



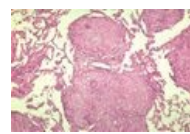

Sarkoidóza - výv...
600 × 394; 99 KB



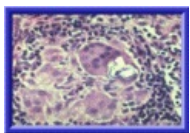

Schaumanovy in...
214 × 148; 14 KB



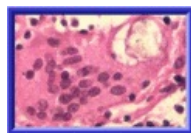

Schaumanovy in...
212 × 146; 11 KB



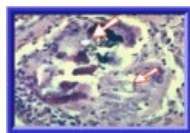

Schaumanovy in...
214 × 146; 14 KB



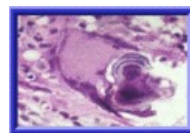

Schaumanovy in...
214 × 148; 11 KB



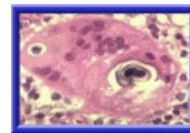

Schaumanovy in...
214 × 150; 12 KB



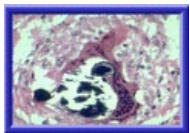

Schaumanovy in...
216 × 151; 14 KB



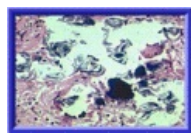

Schaumanovy in...
215 × 146; 15 KB



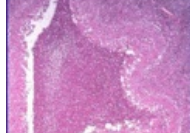

Suppurative stell...
354 × 311; 45 KB



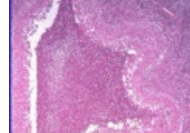

Suppurative stell...
359 × 315; 45 KB



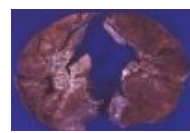

Tn sarcoid gross l...
100 × 66; 2 KB



Tuberkulóza 001...
600 × 371; 49 KB



Tuberkulóza 002...
600 × 401; 65 KB



Tuberkulóza 003...
600 × 436; 75 KB



Tuberkulóza 004...
600 × 400; 45 KB



Tuberkulóza 005...
600 × 517; 84 KB



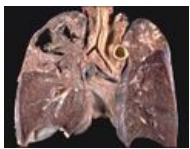

Tuberkulóza 006....
600 × 460; 72 KB



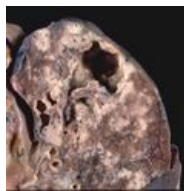

Tuberkulóza 007....
600 × 617; 84 KB



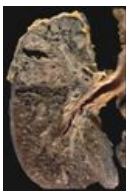

Tuberkulóza 008....
400 × 600; 67 KB



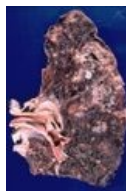

Tuberkulóza 009....
403 × 601; 81 KB



Tuberkulóza 010....
408 × 600; 66 KB



Tuberkulóza 011....
400 × 581; 94 KB



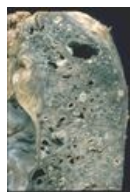

Tuberkulóza 012....
400 × 600; 79 KB



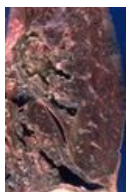

Tuberkulóza 013....
390 × 600; 69 KB



Tuberkulóza 014....
329 × 600; 42 KB



Tuberkulóza 015....
408 × 600; 85 KB



Tuberkulóza 016....
390 × 529; 53 KB



Tuberkulóza 017....
600 × 419; 53 KB



Tuberkulóza 018....
600 × 433; 52 KB



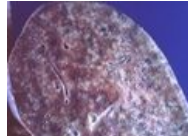

Tuberkulóza 019....
533 × 418; 68 KB



Tuberkulóza 020....
533 × 435; 64 KB



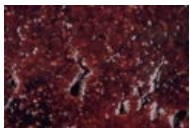

Tuberkulóza 021....
533 × 360; 55 KB



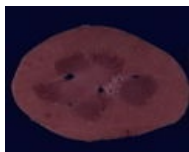

Tuberkulóza 028....
533 × 423; 24 KB



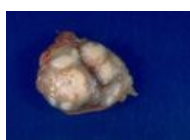

Tuberkulóza 030....
568 × 421; 28 KB



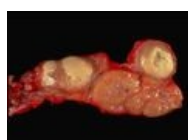

Tuberkulóza 031....
677 × 496; 40 KB



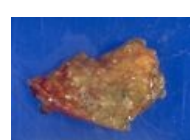

Tuberkulóza 032....
574 × 381; 37 KB



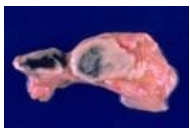

Tuberkulóza 033....
600 × 413; 31 KB



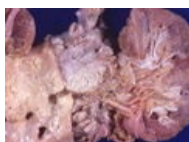

Tuberkulóza 035....
533 × 394; 80 KB



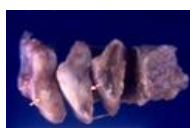

Tuberkulóza 036....
600 × 385; 29 KB



Tuberkulóza 037....
600 × 381; 25 KB



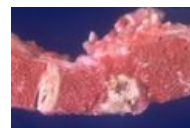

Tuberkulóza 038....
600 × 400; 43 KB



Tuberkulóza 039....
600 × 319; 47 KB



Tuberkulóza 040....
600 × 421; 44 KB



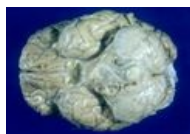

Tuberkulóza 041....
600 × 424; 47 KB



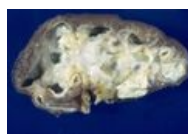

Tuberkulóza 042....
600 × 409; 42 KB



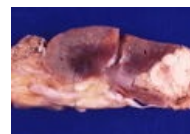

Tuberkulóza 043....
533 × 372; 53 KB



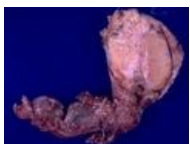

Tuberkulóza 044....
600 × 458; 42 KB



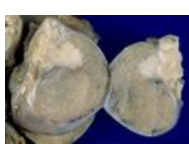

Tuberkulóza 045....
600 × 414; 49 KB



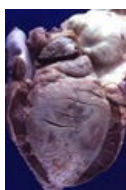

Tuberkulóza 046....
352 × 531; 61 KB



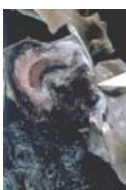

Tuberkulóza 047....
420 × 600; 61 KB



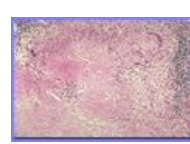

Tuberkulóza - Gr...
310 × 210; 29 KB



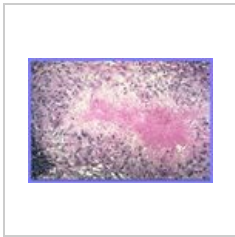

Tuberkulóza - ne...
310 × 210; 30 KB



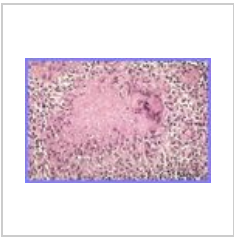

Tuberkulóza - ne...
310 × 210; 33 KB