Portál:Sbírka histologických preparátů (1. LF UK)/Mužský pohlavní systém

Popisky k preparátům

Fotky preparátů



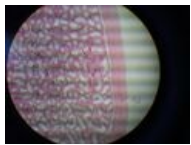

Varle 1



Varle 2



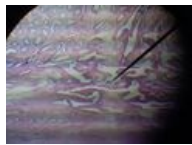

Varle 3



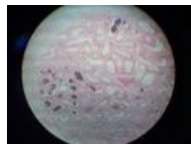

Nadvarle 1



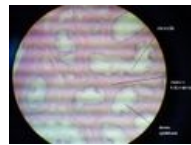

Nadvarle 2



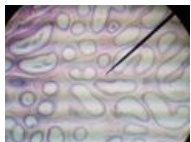

Ductus epididymidis



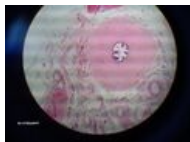

Funiculus spermaticus 1



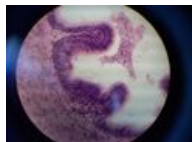

Funiculus spermaticus 2



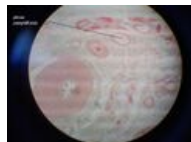

Funiculus spermaticus 3



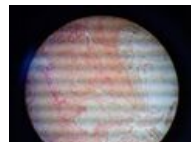

Glandula vesiculosa 1



Glandula vesiculosa 2



Glandula vesiculosa 3



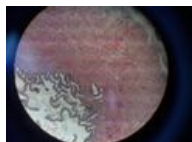

Glandula vesiculosa 4



Glandula vesiculosa 5



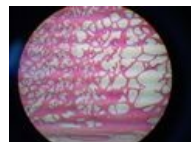

Prostata 1



Prostata 2



Prostata 3

Odkazy

Další obrázky

- Testes (preparát)

Další články

- Atlas histologických preparátů/Mužský pohlavní systém
- Modul Buněčné základy medicíny (3. LF)