Portál:Smyslový systém



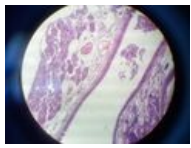

Čichová sliznice 1



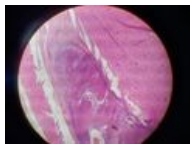

Čichová sliznice 2



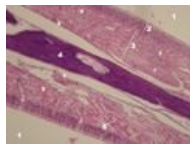

Čichová sliznice 3



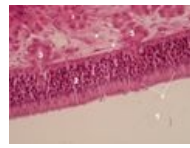

Čichová sliznice 4



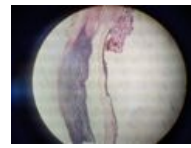

Přední segment
oka 1



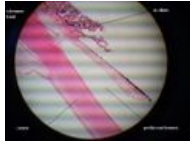

Přední segment
oka 2



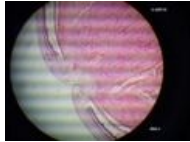

Zadní segment oka
1



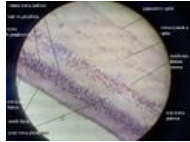

Zadní segment oka
2



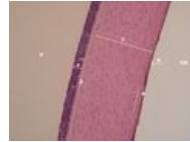

Rohovka 1



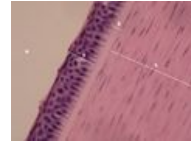

Rohovka 2



Rohovka 3



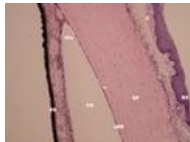

Rohovka 4



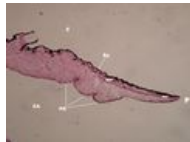

Rohovka 5



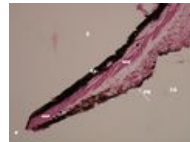

Duhovka 1



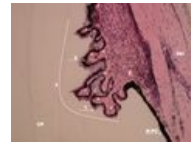

Řasnaté těleso 1



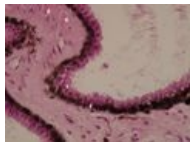

Řasnaté těleso 2



Čočka 1



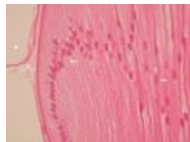

Čočka 2



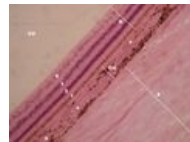

Sítnice 1



Skléra a choroidea
1



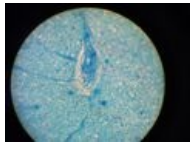

Zrakový nerv 1



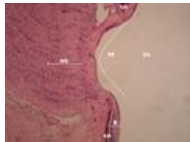

Zrakový nerv 2



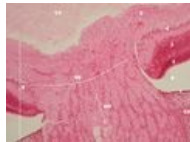

Zrakový nerv 3



Zrakový nerv 4



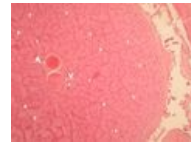

Zrakový nerv 5



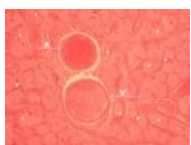

Zrakový nerv 6



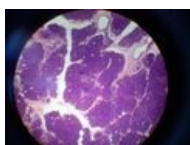

Slzná žláza 1



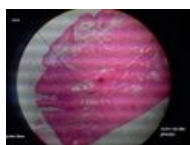

Víčko 1



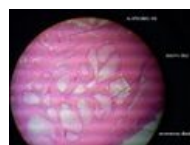

Víčko 2



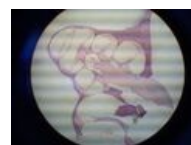

Vnitřní ucho 1



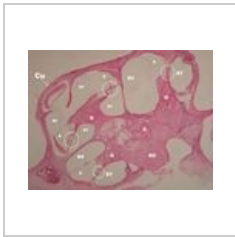

Vnitřní ucho 2



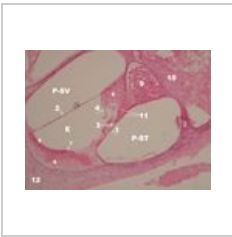

Vnitřní ucho 3



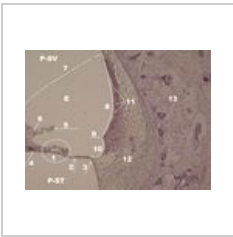

Vnitřní ucho 4



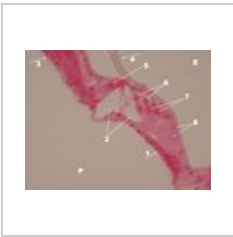

Vnitřní ucho 5



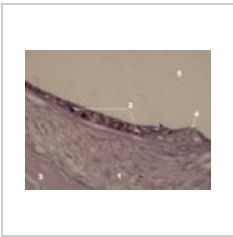

Vnitřní ucho 6



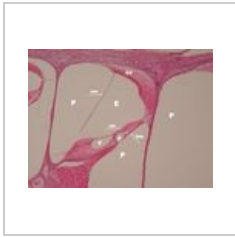

Vnitřní ucho 7



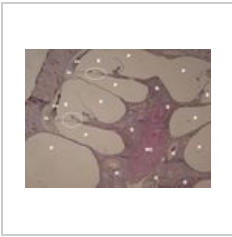

Vnitřní ucho 8



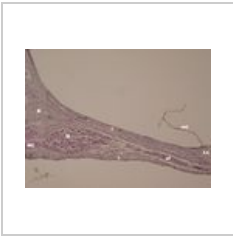

Vnitřní ucho 9



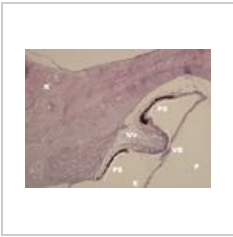

Vnitřní ucho 10



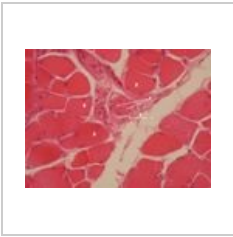

Svalové vřeténko 1



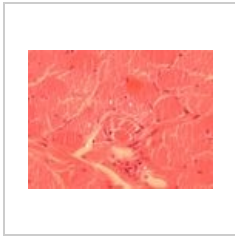

Svalové vřeténko 2



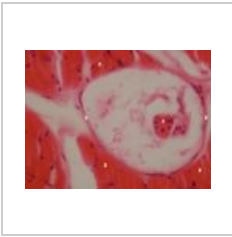

Svalové vřeténko 3



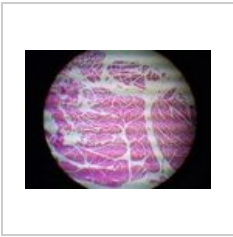

Svalové vřeténko 4



Vater-Paciniho
tělísko 1