Soubor:Arcus corneae senilis.JPG




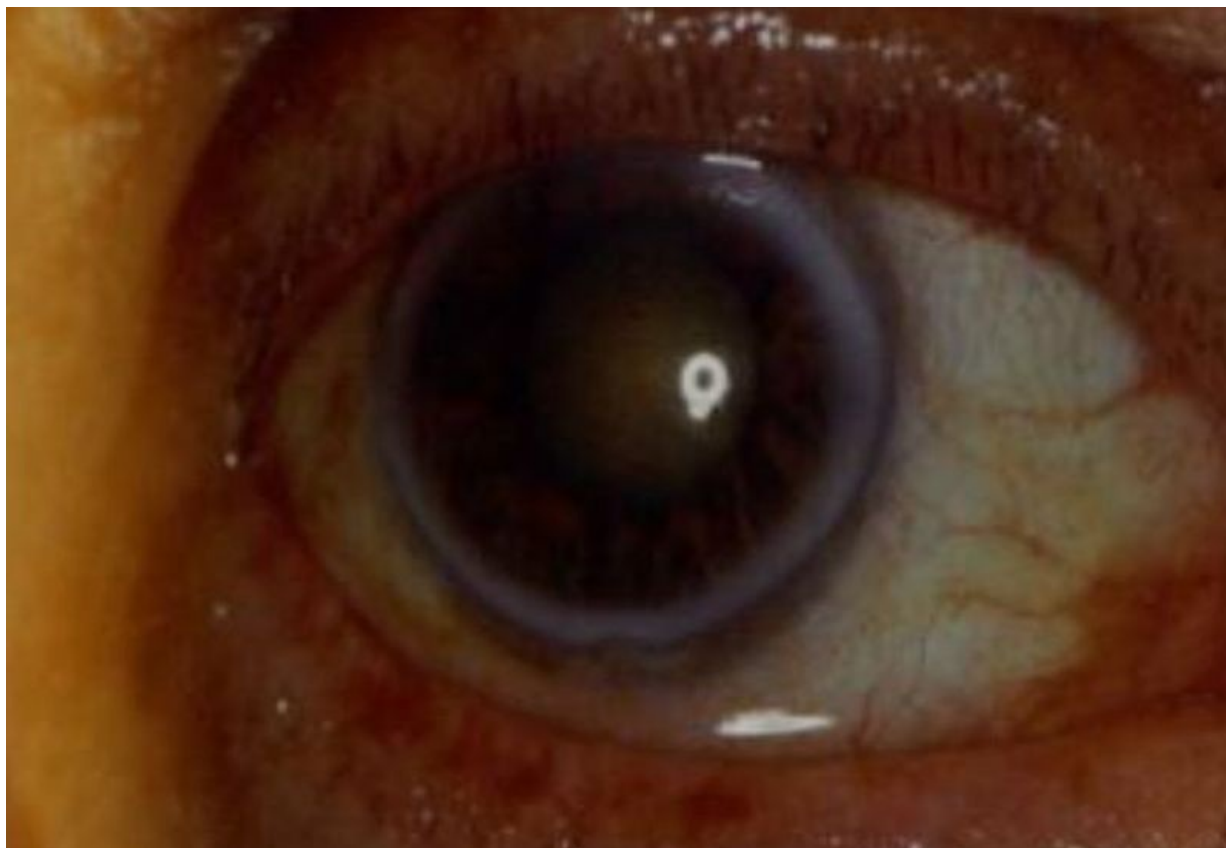

Size of this preview: 800 × 549 pixels.

Original file (942 × 647 pixels, file size: 52 KB, MIME type: image/jpeg)

Popis	Arcus corneae senilis oka
Zdroj	Oční klinika FN Hradec Králové
Datum	<i>nezadáno</i>
Autor	Oční klinika FN Hradec Králové
Licence	Vyhrazeno jen pro přímé užití na stránkách WikiSkripta.eu

File history

Click on a date/time to view the file as it appeared at that time.

	Date/Time	Thumbnail	Dimensions	User	Comment
current	21:20, 30 November 2012		942 × 647 (52 KB)	Adnav (talk contribs)	<div> {{Soubor popis = Arcus corneae senilis oka zdroj = Oční klinika FN Hradec Králové datum = autor = Oční klinika FN Hradec Králové licence = {{WS_licence}} }} Kategorie:Oční lékařství Kategorie:Obrázky</div>

You cannot overwrite this file.

File usage

The following 4 pages use this file:

- Arcus corneae senilis
- Poruchy lipidového metabolismu (podrobně)
- Primární hypercholesterolemie
- Rohovková depozita

Metadata

This file contains additional information, probably added from the digital camera or scanner used to create or digitize it.

If the file has been modified from its original state, some details may not fully reflect the modified file.

Author	adnav
Date and time of data generation	14:45, 30 November 2012