# Soubor:Chronic lung abscess chronicky plicni absces 20x.jpg



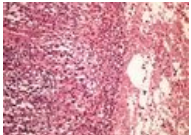
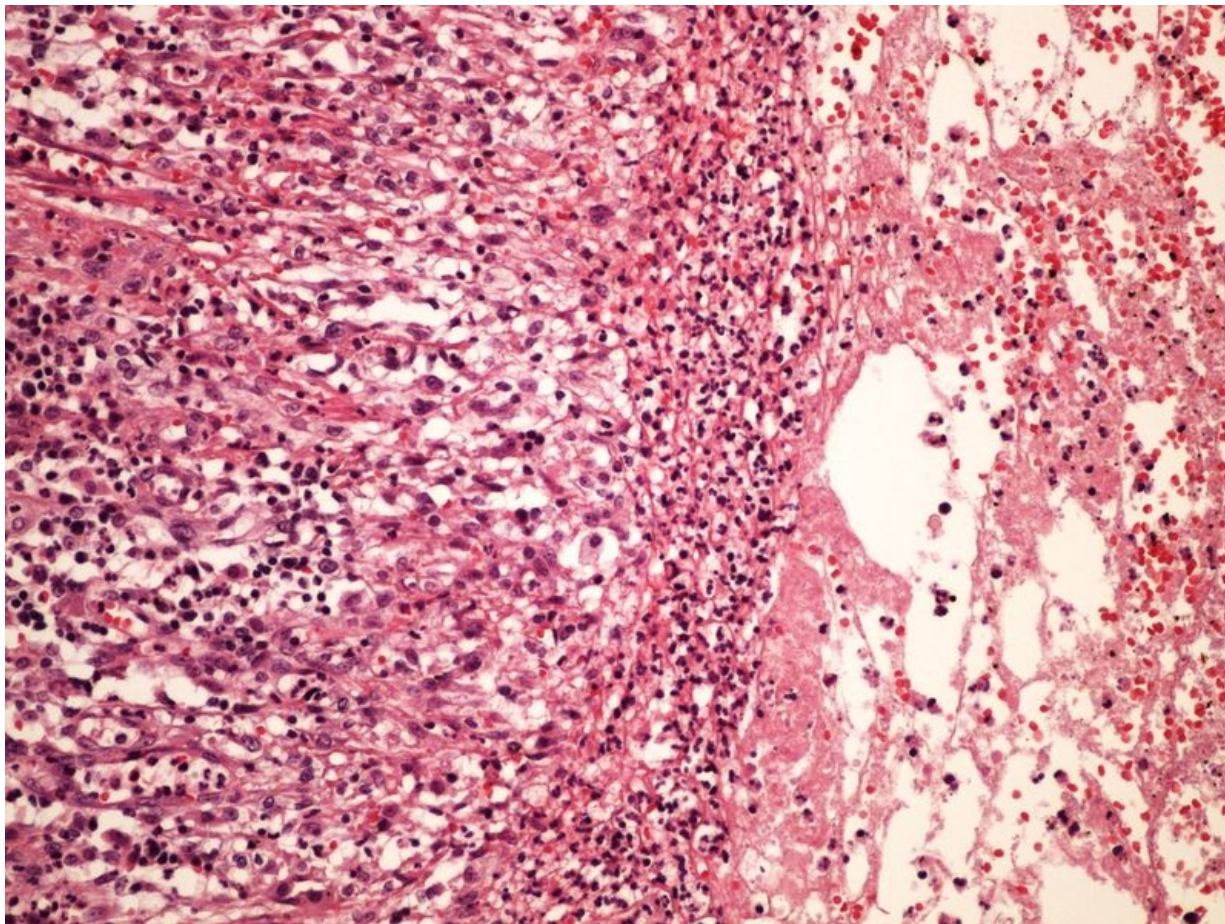

Size of this preview: 800 × 600 pixels.

Original file (2,560 × 1,920 pixels, file size: 3.17 MB, MIME type: image/jpeg)

<b>Popis</b>	chronicky plicni absces 20x - mikroskopický snímek
<b>Zdroj</b>	vlastní dílo
<b>Datum</b>	2013-10-28
<b>Autor</b>	Patologie3LF
<b>Licence</b>	Vyhrazeno jen pro přímé užití na stránkách WikiSkripta.eu

## File history

Click on a date/time to view the file as it appeared at that time.

	Date/Time	Thumbnail	Dimensions	User	Comment
current	<b>17:32, 31 October 2013</b>		2,560 × 1,920 (3.17 MB)	Patologie3LF (talk   contribs)	VicuñaUploader 1.18

You cannot overwrite this file.

## File usage

The following 3 pages use this file:

- Modul OZPP - Praktikum č. 6
- Modul OZPP - Praktikum č. 6 (zoom)
- Modul Obecné základy patologie a patofyziologie - Přehled preparátů

## Metadata

This file contains additional information, probably added from the digital camera or scanner used to create or digitize it.

If the file has been modified from its original state, some details may not fully reflect the modified file.