Soubor:Flexor-carpi-radialis.png



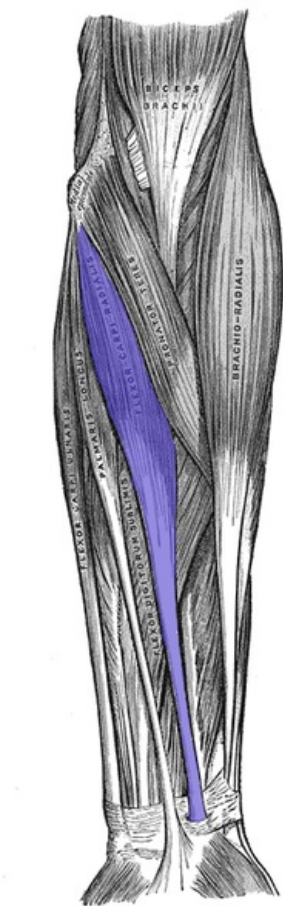

Size of this preview: 194 × 598 pixels.

Original file (227 × 700 pixels, file size: 97 KB, MIME type: image/png)

 **Open in Media Viewer** 

This file is from Wikimedia Commons and may be used by other projects. The description on its file description page there is shown below.


Popis kartičky Flexor-carpi-radialis

Summary

Description	Musculus flexor carpi radialis
Source	en:WP
Author	Grays Anatomy, modified by en:user Selket

Licensing

This work is in the **public domain** in its country of origin and other countries and areas where the copyright term is the author's **life plus 70 years or fewer**.

 You must also include a United States public domain tag to indicate why this work is in the public domain in the United States. Note that a few countries have copyright terms longer than 70 years: Mexico has 100 years, Jamaica has 95 years, Colombia has 80 years, and Guatemala and Samoa have 75 years. This image may *not* be in the public domain in these countries, which moreover do *not* implement the rule of the shorter term. Honduras has a general copyright term of 75 years,

but it *does* implement the rule of the shorter term. Copyright may extend on works created by French who died for France in World War II (more information), Russians who served in the Eastern Front of World War II (known as the Great Patriotic War in Russia) and posthumously rehabilitated victims of Soviet repressions (more information).

This file has been identified as being free of known restrictions under copyright law, including all related and neighboring rights. (<https://creativecommons.org/publicdomain/mark/1.0/deed.en>)

File history

Click on a date/time to view the file as it appeared at that time.

	Date/Time	Thumbnail	Dimensions	User	Comment
current	22:37, 24 July 2007		227 × 700 (97 KB)	wikimediacommons>Uwe Gille	{{Information Description=Musculus flexor carpi radialis Source=en:WP Date= Author=Grays Anatomy, modified by en:user Selket Permission= other_versions= }} Category:Anatomy

File usage

The following 4 pages use this file:

- Musculus flexor carpi radialis
- Svaly horní končetiny (tabulka)
- Uživatel:MuffinPie/Pískoviště
- Diskuse s uživatelem:Vari/Archiv