Kategorie:Patologie

Subcategories

This category has the following 3 subcategories, out of 3 total.

H

- ▶ Histopatologické preparáty (1 C, 1 P, 548 F)

P

- ▶ Patologická schémata (44 F)
- ▶ Patologické preparáty (1. LF UK) (83 P, 215 F)

Pages in category "Patologie"

The following 200 pages are in this category, out of 887 total.

(previous page) (next page)

A

- Abraze (stomatologie)
- Absces
- Absces plic
- Achalázie
- Achondroplázie
- Actinomyces israeli
- Adaptace tkání a orgánů
- Addisonova choroba
- Adenoameloblastom
- Adenom
- Adnexitida
- Aftózní stomatitida
- Akantóza
- Aktinomykóza
- Akutní autoimunitní trombocytopenická purpura
- Akutní bronchitida
- Akutní faryngitida
- Akutní lymfoblastická leukemie
- Akutní lymfoblastická leukémie
- Akutní myeloidní leukemie
- Akutní nekróza pankreatu
- Akutní pankreatitida (laboratorní diagnostika)
- Akutní subdurální hematom
- Akutní zánět
- Albinismus
- Alergická onemocnění dýchacího ústrojí
- Alergická profesionální onemocnění dýchacích cest a plic
- Alergie
- Alportův syndrom
- Alveolitis purulenta
- Alzheimerova choroba
- Ameloblastický fibrom
- Ameloblastom
- Amyloidóza
- Amyloidóza ledvin
- Amyloidóza/PGS
- Anafylaxe
- Aneurysma
- Angina pectoris
- Angiofibrom nosohltanu
- Aničkovovy buňky
- Ankylozující spondylartritida
- Anorganické látky v budovách
- Antrakóza
- Antrax
- Anémie
- Anémie chronických chorob

- Anémie chronických chorob
- Aortální stenóza
- Apoptóza
- Arachnoidální cysty
- Arterioskleróza
- Arthritis uratica
- Arthrogryposis multiplex congenita
- Arytmogenní kardiomyopatie
- Aschoffovy buňky
- Ascites
- Asfyxie
- Astma
- Astrocytom
- Atelektáza
- Ateroskleróza
- Atopický ekzém
- Atrice
- Atrofie
- Atrézie jícnu
- Atypické pneumonie
- Autoimunitní onemocnění
- Autoimunitní pankreatitida
- Avaskulární kostní nekróza
- Azbest
- Azbestóza
- Azotemie

B

- Bakteriální endokarditis (preparát)
- Bakteriémie
- Balzerova nekróza
- Bannayan-Riley-Ruvalcabaův syndrom
- Barrettův jícen
- Bartterův syndrom
- Barvení hematoxylin-eosin
- Bazaliom
- Bazaliom/PGS
- Bence-Jonesova bílkovina
- Benigní
- Benigní hyperplazie prostaty
- Benigní nádory ledvin
- Benigní nádory slinných žláz
- Benigní onemocnění prsu
- Biologické vlastnosti nádorů
- Biológia nádorového rastu
- Biopsie
- Blackfanova-Diamondova anémie
- Boerhaaveův syndrom
- Botulismus
- Bowenova nemoc
- BRCA
- Brennerův tumor
- Bronchiektázie
- Bronchiolitida
- Bronchogenní karcinom
- Bronchogenní karcinom/PGS
- Brucelóza
- Brutonova agamaglobulinemie
- Buddův-Chiariho syndrom
- Burkittův lymfom
- Buňka
- Bércový vřed
- Bílkoviny v séru a moči (1. LF UK, VL)

C

- Candidosis
- Cementom
- Charcotův-Marieův-Toothův syndrom
- Charvátův příznak
- Cherubismus
- Chlopenní vady
- Choledocholitiáza
- Cholelitiáza

- Cholesteatom
- Chondrom
- Chondrosarkom
- Choroby nehtů
- Chronická (autoimunitní) tyreoiditida
- Chronická bronchitida
- Chronická cholecystitida
- Chronická lymfatická leukemie
- Chronická myeloidní leukemie
- Chronická onemocnění plic
- Chronická pankreatitida
- Chronické leukemie (rozcestník)
- Chronický subdurální hematom
- Chronický zánět
- Chřipka
- Cirkulační kolaps
- Cirkulující nádorové buňky
- Cor pulmonale
- Cowdenové syndrom
- Crohnova choroba
- Crohnova choroba/etiopatogeneze
- Cronkhite-Canada syndrom
- Cushingův syndrom
- Cysta choledochu
- Cystická fibróza
- Cystická medionekróza
- Cysty
- Cytopatologie
- Céliakie

D

- Decubitus
- Defekt septa komor
- Defekt septa síní
- Degenerativní onemocnění krční páteře
- Dehydratace (pediatrie)
- Uživatel:DenKazeka/Pískoviště Crohn
- Depistáž
- Dermatitis contacta allergica
- Dermatitis herpetiformis
- Dermatitis perioralis
- Dermatitis seborrhoica
- Dermatofytózy
- Deterministické účinky ionizujícího záření
- Diabetes mellitus
- Diabetes mellitus 1. typu (endokrinologie)
- Diabetická noha
- Dialyzační amyloidóza
- Diastrofický dwarfismus
- Diferenciální diagnostika ikteru
- Diftérie
- Dilatační kardiomyopatie
- Disekce hrudní aorty
- Diseminovaná intravaskulární koagulace
- Distribuční šok
- Divertikly jícnu
- Divertikulární nemoc tlustého střeva
- Druhy kloubních poranění a zásady léčení
- Dunbarův syndrom
- Dysmenorrhoea
- Dysplázia
- Dystrofie
- Dysurie
- Dědičné metabolické poruchy komplexních molekul
- Dětská struma
- Důsledky portální hypertenze

E

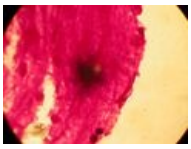
- Edém mozku
- Ehrlichióza
- Ekchymóza
- Embolie
- Embolus

- Emfyzém
- Encefalitida
- Encefalopatie
- Enchondromatóza
- Endokarditida
- Endokrinní onemocnění gonád
- Endometrióza
- Eosinofilní angiocentrická fibróza
- Eozinofilie
- Eozinopenie
- Ependymom (patologie)
- Epidermolysis bullosa congenita
- Epidurální hematom
- Epikríza
- Epilepsie
- Epileptický záchvat

(previous page) (next page)

Media in category "Patologie"

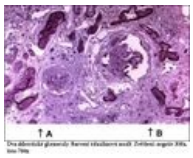
The following 149 files are in this category, out of 149 total.



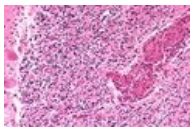
Actinomyces isra...
2,272 × 1,704; 787 KB



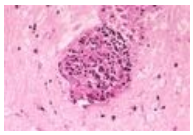
AdenokarzinomL...
110 × 60; 10 KB



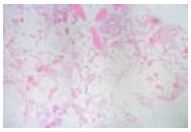
Alportův syndro...
352 × 282; 76 KB



Angiitis cns A72-...
533 × 352; 110 KB



Angiitis cns A72-...
533 × 361; 56 KB



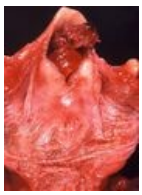
Angiolipoma.jpg
1,726 × 1,149; 737 KB



Apirated korn ker...
444 × 640; 209 KB



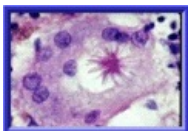
Aspiration 1.jpg
331 × 500; 139 KB



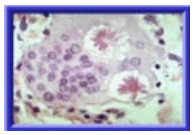
Aspiration 2.jpg
465 × 640; 167 KB



Aspiration pneu...
451 × 640; 316 KB



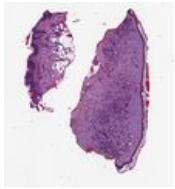
Asteroidní tělísko...
211 × 142; 12 KB



Asteroidní tělísko...
215 × 146; 12 KB



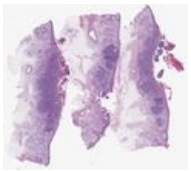
Basalzellkarzino...
480 × 924; 131 KB



Basalzellkarzino...
360 × 391; 45 KB



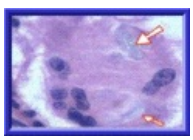
Basalzellkarzino...
390 × 1,084; 134 KB



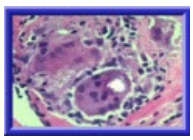
Basalzellkarzino...
1,799 × 1,600; 1.08 MB



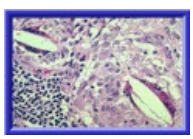
BCC superfiziell 3...
240 × 669; 28 KB



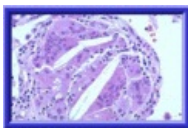
Calcium-oxalátov...
213 × 147; 11 KB



Calcium-oxalátov...
214 × 150; 14 KB



Cholesterolový kr...
214 × 144; 16 KB



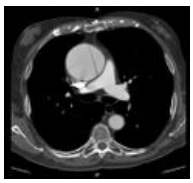
Cholesterolový kr...
212 × 140; 11 KB



Crohn1.jpg
300 × 250; 83 KB



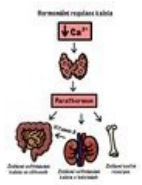
Crohn2.jpg
300 × 254; 73 KB



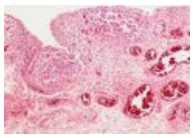
Disekce ascende...
1,046 × 977; 212 KB



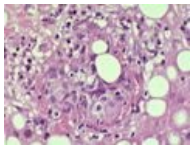
Disekce descend...
1,017 × 766; 193 KB



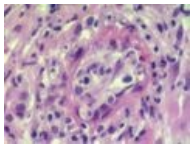
Down regulace C...
1,668 × 2,154; 347 KB



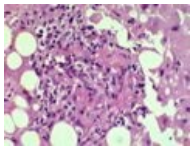
Extrapulmonální ...
533 × 370; 92 KB



Fibrin ring granul...
533 × 403; 83 KB



Fibrin ring granul...
533 × 400; 64 KB



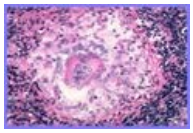
Fibrin ring granul...
533 × 407; 77 KB



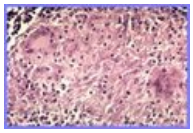
GIST staging.pdf
1,239 × 1,754; 88 KB



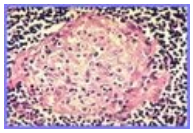
Granulom.jpg
615 × 464; 62 KB



Granuloma non-n...
310 × 210; 28 KB



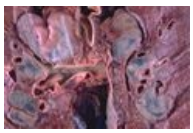
Granuloma non-n...
310 × 210; 31 KB



Granuloma non-n...
310 × 210; 35 KB



Gross sarcoid bhl...
500 × 333; 46 KB



Gross sarcoid bhl...
600 × 397; 74 KB



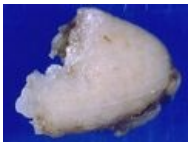
Gross sarcoid bhl...
424 × 600; 67 KB



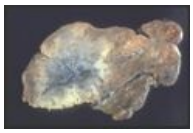
Gross sarcoid ho...
500 × 333; 48 KB



Gross sarcoid ho...
768 × 512; 98 KB



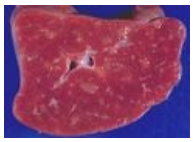
Gross sarcoid LN...
600 × 446; 47 KB



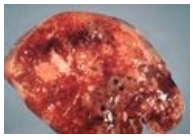
Gross sarcoid no...
500 × 333; 29 KB



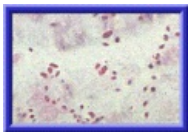
Gross sarcoid sca...
500 × 333; 60 KB



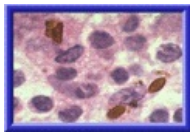
Gross sarcoid spl...
600 × 428; 55 KB



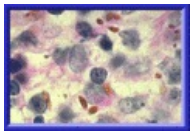
Gross sarcoid spl...
600 × 420; 62 KB



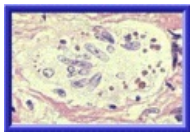
Hamazakiho-Wes...
216 × 149; 11 KB



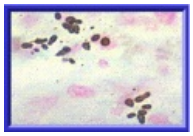
Hamazakiho-Wes...
215 × 149; 12 KB



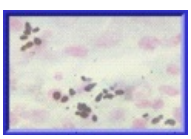
Hamazakiho-Wes...
212 × 144; 12 KB



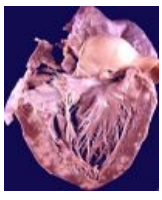
Hamazakiho-Wes...
213 × 147; 12 KB



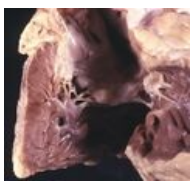
Hamazakiho-Wes...
212 × 146; 10 KB



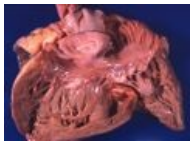
Hamazakiho-Wes...
210 × 142; 7 KB



Heart-sarcoidosis...
400 × 481; 47 KB



Hypertrofie PK 2.j...
640 × 599; 129 KB



Hypertrofie PK.jpg
500 × 369; 141 KB



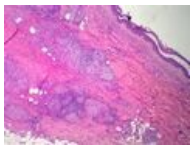
Incidence a mort...
667 × 503; 62 KB



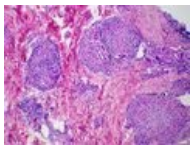
JCutanAesthetSur...
743 × 558; 60 KB



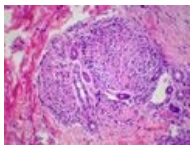
Kidneyamy.jpg
768 × 512; 73 KB



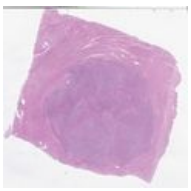
Kveim test 1.jpg
533 × 400; 104 KB



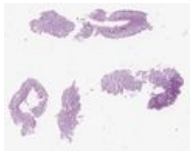
Kveim test 2.JPG
533 × 400; 111 KB



Kveim test 3.JPG
533 × 400; 82 KB



Leiomyom 10 28...
1,440 × 1,418; 710 KB



LG tubulární ade...
747 × 599; 63 KB



Lymf odtok prsu.j...
1,448 × 1,236; 162 KB



Lymfom.PNG
482 × 450; 476 KB



Mallory-Weiss sy...
1,143 × 551; 186 KB



Meckelův diverti...
3,264 × 2,448; 1.7 MB



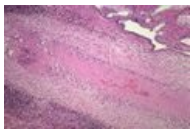
Meta játra.jpg
400 × 320; 79 KB



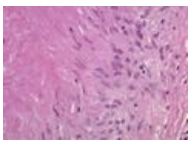
Myoma.png
1,736 × 1,345; 942 KB



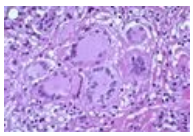
Necrobiotic post-...
533 × 310; 62 KB



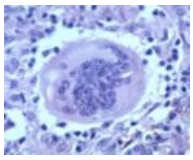
Necrobiotic post-...
533 × 355; 87 KB



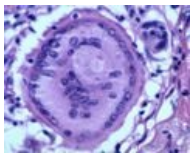
Necrobiotic post-...
533 × 387; 45 KB



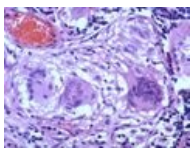
Obrovské mnoho...
533 × 360; 72 KB



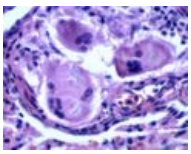
Obrovské mnoho...
533 × 429; 54 KB



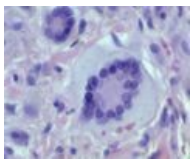
Obrovské mnoho...
533 × 427; 57 KB



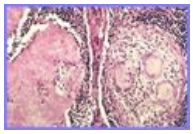
Obrovské mnoho...
533 × 404; 71 KB



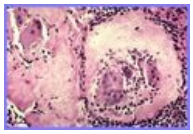
Obrovské mnoho...
533 × 411; 56 KB



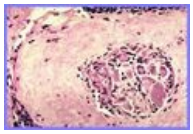
Obrovské mnoho...
533 × 438; 46 KB



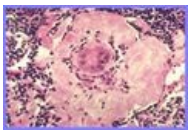
Osud granulomu ...
310 × 210; 32 KB



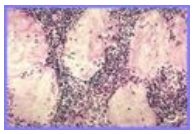
Osud granulomu ...
310 × 210; 28 KB



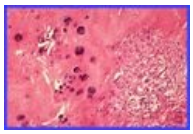
Osud granulomu ...
310 × 210; 27 KB



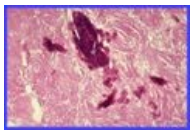
Osud granulomu ...
310 × 210; 28 KB



Osud granulomu ...
310 × 210; 28 KB



Osud granulomu ...
310 × 210; 25 KB



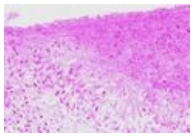
Osud granulomu ...
310 × 210; 25 KB



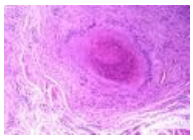
Pancreas-anulare...
3,086 × 2,182; 415 KB



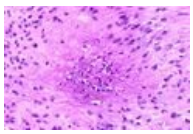
Primární hyperpa...
1,668 × 2,154; 467 KB



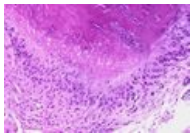
Rheumatoid nod ...
533 × 367; 53 KB



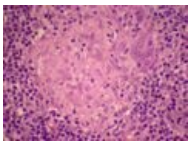
Rheumatoid nod ...
533 × 371; 93 KB



Rheumatoid nod ...
533 × 357; 60 KB



Rheumatoid nod ...
533 × 370; 69 KB



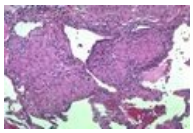
Sarcoid -LN2 SP0...
533 × 392; 60 KB



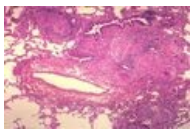
Sarcoid gross liv...
533 × 423; 18 KB



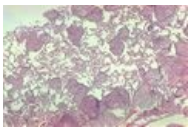
Sarcoid gross lun...
400 × 683; 62 KB



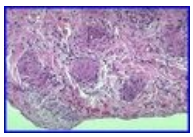
Sarcoid lunginv1...
600 × 401; 84 KB



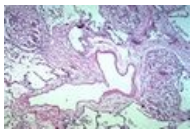
Sarcoid lunginv1...
600 × 396; 97 KB



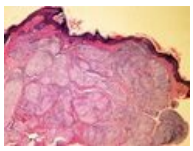
Sarcoid lunginv2...
600 × 394; 116 KB



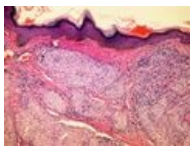
Sarcoid lunginv6...
262 × 178; 24 KB



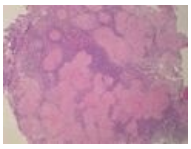
Sarcoid lunginv7...
600 × 399; 126 KB



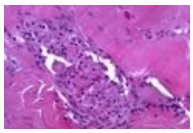
Sarcoid skin S75-...
608 × 456; 182 KB



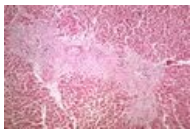
Sarcoid skin S75-...
608 × 456; 179 KB



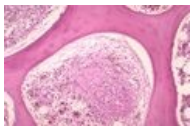
Sarcoid-LN SP03-...
533 × 400; 68 KB



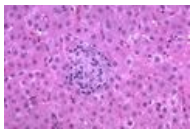
Sarcoidosis extra...
600 × 400; 57 KB



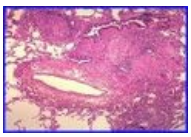
Sarcoidosis extra...
600 × 401; 114 KB



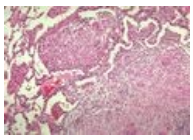
Sarcoidosis extra...
600 × 392; 80 KB



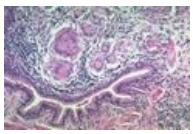
Sarcoidosis extra...
600 × 398; 65 KB



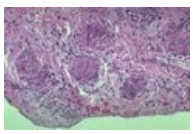
Sarkoidóza - hist...
262 × 178; 24 KB



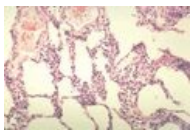
Sarkoidóza - hist...
600 × 414; 125 KB



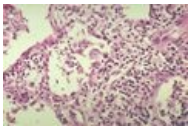
Sarkoidóza - hist...
600 × 398; 106 KB



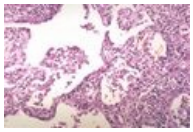
Sarkoidóza - hist...
600 × 393; 87 KB



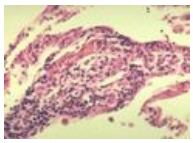
Sarkoidóza - výv...
600 × 401; 72 KB



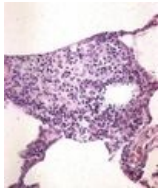
Sarkoidóza – výv...
600 × 396; 75 KB



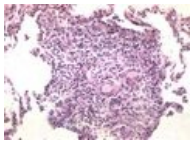
Sarkoidóza – výv...
600 × 399; 91 KB



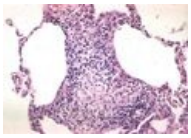
Sarkoidóza – výv...
600 × 432; 67 KB



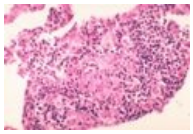
Sarkoidóza – výv...
490 × 587; 97 KB



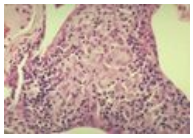
Sarkoidóza – výv...
600 × 441; 88 KB



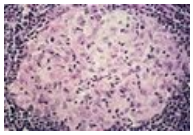
Sarkoidóza – výv...
600 × 419; 83 KB



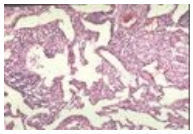
Sarkoidóza – výv...
600 × 406; 62 KB



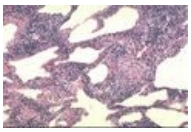
Sarkoidóza – výv...
600 × 420; 75 KB



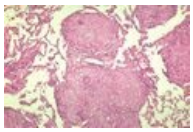
Sarkoidóza – výv...
600 × 409; 87 KB



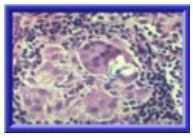
Sarkoidóza – výv...
600 × 406; 125 KB



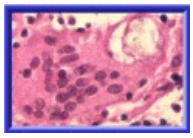
Sarkoidóza – výv...
585 × 383; 107 KB



Sarkoidóza – výv...
600 × 394; 99 KB



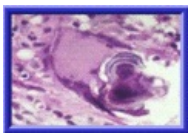
Schaumanovy in...
214 × 148; 14 KB



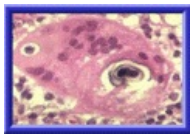
Schaumanovy in...
212 × 146; 11 KB



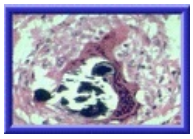
Schaumanovy in...
214 × 146; 14 KB



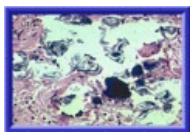
Schaumanovy in...
214 × 148; 11 KB



Schaumanovy in...
214 × 150; 12 KB



Schaumanovy in...
216 × 151; 14 KB



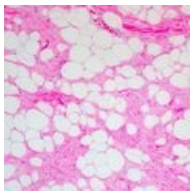
Schaumanovy in...
215 × 146; 15 KB



Sekundární hype...
1,668 × 2,154; 302 KB



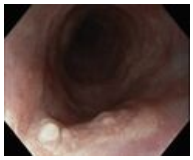
Snímek 134.JPEG
4,000 × 3,000; 2.02 MB



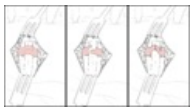
Spindle cell lipo...
442 × 442; 196 KB



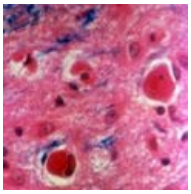
Spinocel.jícen2.JPG
646 × 528; 281 KB



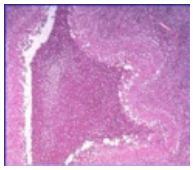
SpinocelJícenJPG...
647 × 530; 243 KB



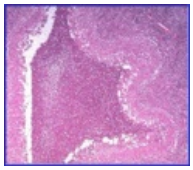
Stenozující tendo...
1,500 × 823; 169 KB



Subakutní skeróz...
300 × 300; 36 KB



Suppurative stell...
354 × 311; 45 KB



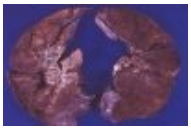
Suppurative stell...
359 × 315; 45 KB



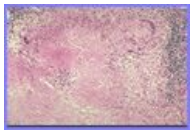
Tabár I-V.png
5,627 × 1,757; 816 KB



Terciární hyperp...
1,668 × 2,154; 328 KB



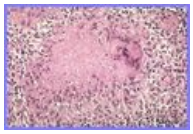
Tn sarcoid gross l...
100 × 66; 2 KB



Tuberkulóza – Gr...
310 × 210; 29 KB



Tuberkulóza – ne...
310 × 210; 30 KB



Tuberkulóza – ne...
310 × 210; 33 KB



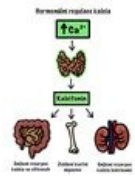
Tuberkulźa 003.jpg
600 × 476; 64 KB



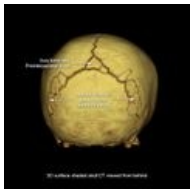
Tumor sigma.JPG
348 × 295; 20 KB



Třešňová skvrna....
1,991 × 2,072; 443 KB



Up regulace Ca.j...
1,668 × 2,154; 330 KB



WormianBones.jpg
820 × 820; 65 KB