Soubor:Auricularis superior.png



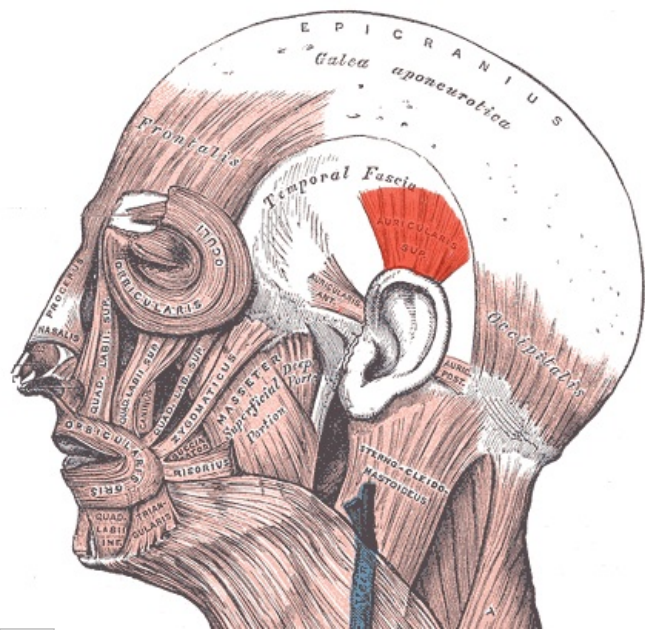

This image can contain annotations.
Move the mouse over the image to display.
No higher resolution available.

Auricularis_superior.png (428 × 410 pixels, file size: 156 KB, MIME type: image/png)

Open in Media Viewer

This file is from Wikimedia Commons and may be used by other projects. The description on its file description page there is shown below.

Popis kartičky Auricularis superior

Description	Auricularis superior muscle
Date	20 December 2007
Source	modified from Image:Gray378.png
Author	Uwe Gille
Permission (Reusing this file)	PD
Other versions	Image:Gray378.png

Unless stated otherwise, this image is from the 20th U.S. edition of *Gray's Anatomy of the Human Body*, originally published in 1918 and therefore lapsed into the public domain. A copy of Gray's Anatomy can be found on Bartleby (<http://www.bartleby.com/107/>) and also on Yahoo! (<http://education.yahoo.com/reference/gray/>).



This image is in the **public domain** because it is a mere mechanical scan or photocopy of a public domain original, or – from the available evidence – is so similar to such a scan or photocopy that no copyright protection can be expected to arise. The original itself is in the public domain for the following reason:

This work is in the **public domain** in its country of origin and other countries and areas where the copyright term is the author's **life plus 100 years or fewer**.

This work is in the **public domain** in the United States because it was published (or registered with the U.S. Copyright Office) before January 1, 1929.


This tag is designed for use where there may be a need to assert that any enhancements (eg brightness, contrast, colour-matching, sharpening) are in themselves insufficiently creative to generate a new copyright. It can be used where it is unknown whether any enhancements have been made, as well as when the enhancements are clear but insufficient. For known raw unenhanced scans you can use an appropriate {{PD-old}} tag instead. For usage, see Commons:When to use the PD-scan tag.



Note: This tag applies to scans and photocopies only. For photographs of public domain originals taken from afar, {{PD-Art}} may be applicable. See Commons:When to use the PD-Art tag.

File history

Click on a date/time to view the file as it appeared at that time.

	Date/Time	Thumbnail	Dimensions	User	Comment
current	13:50, 20 December 2007		428 × 410 (156 KB)	wikimediacommons>Uwe Gille	<div><div>{{Information Description=Auricularis superior muscle Source=modified from Image:Gray378.png Date=12/20/2007 Author=Uwe Gille Permission=PD other_versions=Image:Gray378.png }}</div><div>Category:Gray's Anatomy plates with help {{Gray's Anatomy plate}}</div></div>

File usage

The following 2 pages use this file:

- Musculus auricularis superior
- Svaly mimické (tabulka)